

Becker Naevus Syndrome of the Lower Body: A New Case and Review of the Literature

Kristina SCHÄFER¹, Boris BAUER¹, Julian DONHAUSER², Andreas KERSTAN¹ and Henning HAMM¹
¹Department of Dermatology, Venereology and Allergology, and ²Institute for Diagnostic and Interventional Radiology, University Hospital Würzburg, Würzburg, Germany

Becker naevus syndrome is a rare epidermal naevus syndrome defined by the co-occurrence of a Becker naevus with various cutaneous, muscular and skeletal anomalies. In the majority of cases, abnormalities exclusively consist of ipsilateral hypoplasia of the breast, areola and/or nipple in addition to the naevus. Here, we report on a 42-year-old woman with an extensive Becker naevus reaching from the left buttock to the left calf verified on histological examination. In addition, there was marked hypoplasia of the fatty tissue of the left thigh confirmed by magnetic resonance imaging in contrast to hyperplasia of the fatty tissue of the left gluteal area. Underlying muscles and bones were not affected. There was no difference in leg lengths. In addition, we review and discuss the features of Becker naevus syndrome with emphasis on 10 reported cases with involvement of the lower body.

Key words: Becker naevus; Becker naevus syndrome; hypoplasia of fatty tissue; lower body.

Accepted Nov 23, 2016; Epub ahead of print Nov 24, 2016

Acta Derm Venereol 2017; 97: 499-504.

Corr: Henning Hamm, Department of Dermatology, Venereology and Allergology, University Hospital Würzburg, Josef-Schneider-Str. 2, DE-97080 Würzburg, Germany. E-mail: hamm_h@ukw.de

Becker naevus is a rather common, benign anomaly, which is clinically characterized by a light- to dark-brown patch or flat plaque with a mean size of 125 cm² and irregular borders (1). In most cases, Becker naevus is localized unilaterally on the upper trunk, mainly the shoulder, chest or scapular region (2). Due to androgen stimulation, it often presents with hypertrichosis and darker colouration in postpubertal males. Tymen et al. (1) reported a prevalence close to 0.52%, whereas De Almeida et al. (3) made the diagnosis in 4.19% of 18-year-old Brazilian males. It is probable that more pronounced visibility, and the resulting greater aesthetic nuisance, in adolescent and adult males led to the erroneous assumption of a substantial male predominance of up to 4.5:1 (4).

On histological examination, Becker naevus shows hyperpigmentation of the basal layer with or without only slightly increased number of melanocytes, variable acanthosis with mild papillomatosis and elongation of rete ridges featuring flat tips. Typically, hypertrophy of the musculi arrectores pilorum and bundles of smooth muscle fibres not related to hair follicles are found in the dermis (5, 6).

Quite a number of dermatoses and cutaneous tumours have been described in spatial conjunction with Becker naevus, such as acneiform lesions (7–11), dermatitis (12), lichen planus (13–15), pityriasis versicolor (16–18), granuloma annulare (19), hypohidrosis (20), overlying ichthyosis (21), Bowen's disease (22), basal cell carcinoma (23), lymphomatoid papulosis (24), multiple leiomyoma cutis (25), osteoma cutis (26), and underlying desmoid tumour (27).

In rare cases, Becker naevus has also been observed in association with developmental anomalies. Thus, in 1997, Happle & Koopman (28) coined the term Becker naevus syndrome (BNS) for the simultaneous presence of Becker naevus with certain cutaneous and subcutaneous, muscular and skeletal defects. Based on rare reports of familial Becker naevus (29–32) and one familial occurrence of BNS (33), the authors proposed paradominant inheritance. However, the genetic basis and mode of transmission are unsolved to date.

In contrast to Becker naevi, the sex ratio in BNS shows a 1.5:1 female predominance of published cases (34). However, this ratio could be incorrect in favour of female cases, since the syndrome is more easily recognized in women. The reason is that the most frequent anomaly in BNS consists of ipsilateral hypoplasia of the breast, areola and/or nipple, which is much more evident in females, albeit not confined to them. Other associated features include supernumerary nipples, scoliosis, vertebral anomalies and shortening or other kind of asymmetry of the upper limbs due to hypoplastic soft tissue (34). While BNS is usually restricted to the upper part of the body, observations involving the lower body are rare. We report on a case of BNS involving one leg and buttock, and review 73 previously published cases of BNS with special regard to its occurrence on the lower body.

CASE REPORT

A 42-year-old woman presented with a dark-brown hyperpigmentation of her left gluteal area and left thigh for cosmetic counselling. She was particularly disturbed by a skin fold of her left buttock drooping over the insertion of the thigh. She reported that the pigmentation had been present since birth and had become progressively darker since the beginning of puberty. Intensification of hyperpigmentation was accompanied by increasing irregularity of the skin surface and hair growth in this

area. Moreover, the patient noticed a slow augmentation of the volume of her left gluteal area and a reduction in the circumference of her left thigh during the last 5 years. Her medical history was otherwise unremarkable. There were no similar cases in her family.

Physical examination revealed aggregated, follicular, slightly elevated, brownish papules, confluent to pigmented plagues at her left gluteal area, the dorsal aspect of the left thigh and the proximal calf (Fig. 1). Hypertrichosis was not evident, as her legs were clean-shaven. However, dermoscopy revealed short-cut terminal hairs. The circumference of her left thigh was significantly reduced compared with the contralateral side (52.5 vs. 57.5 cm). Moreover, the adipose tissue of the left buttock was more bulky than on the right side (distance from spina iliaca to insertion of the thigh 41 vs. 39 cm). The legs were of equal length. A biopsy from the dorsal thigh showed epidermal acanthosis and hyperpigmentation of the basal layer without obvious increase in melanocytes, as well as hypertrophy of smooth muscle fibres, characteristic of Becker naevus (Fig. 2). A magnetic resonance imaging scan of her pelvis and legs confirmed hypoplasia of the fatty tissue of the left thigh and slight hyperplasia of the fatty tissue of the left gluteal area without involvement of the musculoskeletal system (Fig. 3).

Further total body examination showed no abnormalities. In particular, the breasts, axillary and pubic hair growth, as well as the musculoskeletal apparatus of the upper body, were unremarkable.

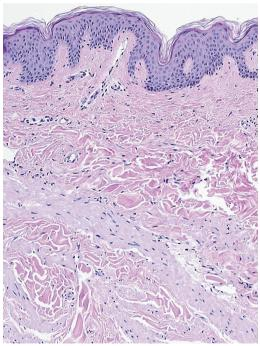

Fig. 2. Histology from the left thigh showing slight papillomatosis, acanthosis and hyperpigmentation of the epidermal basal layer in conjunction with abnormal and separated bundles of smooth muscle in the reticular dermis (haematoxylin and eosin, original magnification ×100).

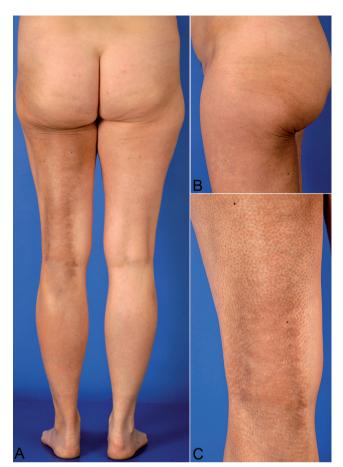

Fig. 1. Becker naevus syndrome involving the left buttock and leg. Note the hyperplasia of fatty tissue of the left gluteal area in contrast to hypoplasia of fatty tissue of the thigh. (A) General view. (B) Lateral view of left buttock and insertion of the thigh. (C) Detail of the lower part of the thigh and hollow of the knee.

DISCUSSION

BNS denotes a Becker naevus in combination with other cutaneous and extracutaneous abnormalities. Possible associations have been well documented in a comprehensive survey of 55 cases of BNS published until 2004 (34). In total, 73 cases have been reported to date. **Table** I provides a summary of all anomalies observed so far (1, 4, 6, 33, 35-79). Of note, facial Becker naevus is an inconstant feature of a maxillofacial syndrome involving bones, teeth, gums, and skin, which is known under the terms hemimaxillofacial dysplasia (80, 81), segmental odontomaxillary dysplasia (82–84), and HATS (hemimaxillary enlargement, asymmetry of the face, tooth abnormalities, and skin findings) syndrome (85, 86). On account of its unclear relation to BNS, cases of HATS syndrome were not considered in Table I. Furthermore, a questionable case of BNS with suggested Becker naevus bilaterally involving the genitocrural area and the neck associated with exceptional neurological, endocrine, cardiac, and further abnormalities, was not included (87).

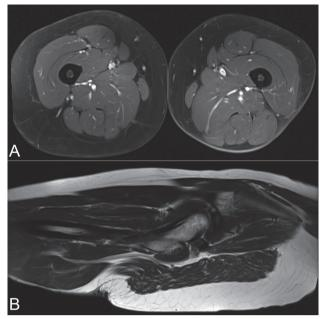

Fig. 3. Magnetic resonance tomography of the femora and left buttock. (A) Magnetic resonance tomography of the femora showing hypoplasia of the fatty tissue on the left thigh as well as a thickened and softly enhancing cutis corresponding to the clinical findings (T1 Turbo spin echo [TSE] fat saturated image after administration of i.v. Gd-DO3A-butrol contrast, axial view). Comment: Fatty tissue appears dark, contrast enhancing structures (vessels, cutis) appear bright. Muscles show intermediate signal intensity. (B) Magnetic resonance tomography showing prominent fatty tissue on the left buttock and hypoplasia of the fatty tissue on the dorsal aspect of the proximal left thigh, as compared to the ventral area (T1 TSE image before administration of i.v. contrast, sagittal view). Comment: Fatty tissue including bone marrow appears bright. Muscles show low to intermediate signal intensity.

Apart from the skin, breast and adipose tissue, bones and muscles are predominantly involved in BNS. Characteristically, associated anomalies are found ipsilateral to the naevus. In only 2 cases the contralateral side of the body was involved (45, 62), and bilateral involvement was noted in just a single case (41). Except for 3 instances, all associated abnormalities were of hypoplastic nature primarily affecting the female breast. It is noteworthy that discrimination between fatty tissue and muscle hypoplasia has been made in only a minority of cases. Items of hyperplasia included soft tissue swelling of the ipsilateral hand (70), hyperplasia of the ipsilateral lower limb (72), and enlargement of the ipsilateral foot (71). In the case presented by us, hypertrophy of the subcutaneous fat of the gluteal area ipsilateral to the naevus was noted.

As in non-syndromic cases, the most common sites of Becker naevus in BNS were shoulder, anterior chest, and scapular region. Less often, the naevus was located at the lower part of the body. Lucky et al. were the first to describe a patient with BNS affecting the lower limbs in 1981 (71). Including our report, 10 cases of BNS affecting parts of the body below the waistline have been reported in English language publications so far (Table II). Seven patients were female and 3 of male sex with a mean and median presenting age of 30 and 34 years, respectively.

In addition to our case, 3 more BNS patients with lipoatrophy of the ipsilateral leg are on record (48, 73), and in another case hypertrophy of the ipsilateral lower limb was observed (72). In 2 cases the leg affected by the naevus was shortened (47, 69). Further abnormalities included bilateral internal tibial torsion (41), accessory perineal scrotum (76) and hypoplasia of the contralateral labium minus (45). In 4 patients with a Becker naevus at the lower extremity the associated anomaly was localized on the upper part of the body (59, 60, 63, 78).

Whether BNS actually involves the lower body significantly less often than the upper one or whether it is underdiagnosed in this region is a matter of speculation. Due to the preferential location of Becker naevus on the upper trunk, together with the spatial relationship

Table I. Extracutaneous anomalies in Becker naevus syndrome, as compiled from the literature

Tissue	Associated anomalies	Cases, n	References
Soft tissue and	Ipsilateral hypoplasia of the breast and/or areola and/or nipple	39	(6, 35–65)
muscles	Contralateral breast hypoplasia	1	(62)
	Supernumerary nipples	13	(62, 66–68)
	Ipsilateral absence or thinning of the pectoralis major muscle	4	(6, 41, 62)
	Ipsilateral hypoplasia of fatty tissue of the trunk	1	(45)
	Ipsilateral hypoplasia of the shoulder girdle	1	(4)
	Asymmetry of the upper extremity	13	(36, 40, 43, 61, 69,70)
	Asymmetry of the lower extremity	9	(47, 71-75),
	Ipsilateral hypoplasia of the temporal region	1	(40)
	Hypoplasia of the sternocleidomastoid muscle	1	(51)
	Sparse hair of the ipsilateral axilla	1	(40)
	Umbilical hernia	1	(41)
	Hypoplasia of the contralateral labium minus	1	(45)
	Accessory scrotum	1	(76)
Bone	Scoliosis	26	(1, 6, 33, 37, 39, 44, 52, 59, 61, 64, 70, 77-78)
	Ipsilateral hypoplasia of fatty tissue of the trunk Ipsilateral hypoplasia of the shoulder girdle Asymmetry of the upper extremity Asymmetry of the lower extremity Ipsilateral hypoplasia of the temporal region Hypoplasia of the sternocleidomastoid muscle Sparse hair of the ipsilateral axilla Umbilical hernia Hypoplasia of the contralateral labium minus Accessory scrotum Scoliosis Spina bifida occulta Pectus excavatum Pectus carinatum Fused accessory cervical ribs Ipsilateral fused capitate and hamate bones Asymmetry of the scapulae	5	(38, 40, 61)
	Pectus excavatum	5	(61, 72, 78-79)
	Pectus carinatum	1	(40)
	Fused accessory cervical ribs	1	(77)
	Ipsilateral fused capitate and hamate bones	1	(70)
	Asymmetry of the scapulae	1	(52)
	Bilateral internal tibial torsion	1	(41)

Table II. Published cases of Becker naevus syndrome involving the lower body

Ref., year of publication	Age, years/Sex	Localization of Becker naevus	Associated anomalies
Lucky et al. (71), 1981	12/F	Posterior aspect of the lower part of the right leg	Larger foot on the ipsilateral side
Szylit et al. (76), 1986	36/M	Left gluteal region	Accessory perineal scrotum
Zarate-Moysen et al. (69), 1992	4/F	Trunk and right leg	Minimal shortening of the ipsilateral leg
Van Gerwen et al. (45), 1993	50/F	Left side of the trunk, dorsa of both thighs	Hypoplasia of the contralateral labium minus, ipsilateral hypoplasia of subcutaneous tissue of the trunk, hypoplasia of the ipsilateral breast
Crone & James (47), 1997	48/M	Left chest, back, upper abdomen and left leg	Hypoplasia of the ipsilateral areola and breast, minimal shortening of the ipsilateral arm, shortening of the ipsilateral leg
Chung et al. (72), 2002	18/M	Bilateral shoulders, scapular area, upper arms, right buttock, and lower limb	Hyperplasia of the ipsilateral lower limb, pectus excavatum
Cox (73), 2002	14/F	Lateral and anterior aspect of the right thigh	Atrophy of the anterolateral aspect of the ipsilateral mid-thigh
Cox (73), 2002	45/F	Right thigh	Lipoatrophy around the ipsilateral thigh
Gauglitz et al. (74), 2013	31/F	Left leg	Lipoatrophy of the ipsilateral leg
Present case, 2017	42/F	Left gluteal area, posterior aspect of the left thigh and calf	Ipsilateral hypoplasia of the fatty tissue of the thigh and hyperplasia of the fatty tissue of the gluteal area

to extracutaneous anomalies, it is tempting to assume a real difference in frequency of body area involvement. On the other hand, when confined to the lower body and lacking the hallmark of unilateral breast hypoplasia, diagnosis of BNS is more challenging. A number of BNS cases located at unusual sites may have been mistaken for other forms of melanosis or for congenital melanocytic naevi (CMN).

Several cutaneous mosaic phenotypes other than Becker naevus may occur in combination with congenital hypoplasia or, more rarely, hyperplasia of subcutaneous fat and deeper structures. A decrease in bulk of subcutaneous tissue is a well-known feature of large and giant CMN highlighted recently in a study on growth and hormone profiling issues (88). Lipomatous soft tissue masses in CMN with diffuse infiltration of the naevomelanocytes within fat lobules are also on record (89). Most of the large, giant and multiple CMN are caused by oncogenic mutations in codon 61 of the NRAS gene (88). Body asymmetry resulting from unilateral trunk and/or limb hypo- or hyperplasia is the most frequent extracutaneous anomaly associated with cutis marmorata telangiectatica congenita (90). Likewise, pronounced lipohypoplasia of the right buttock and thigh as well as hypoplasia of the breast has been observed in phacomatosis cesioflammea (91). This and other types of phakomatosis pigmentovascularis have been shown recently to belong to the group of mosaic heterotrimeric G-protein disorders by detection of activating mutations in GNA11 and GNAQ genes (92). Dysregulated adipose tissue including lipomas, lipohypoplasia, fatty overgrowth, and localized fat deposits is a frequent manifestation of Proteus syndrome caused by somatic activating mutations in the gene encoding the growth-promoting serine/threonine kinase AKT1 (93). Similarly, related overgrowth disorders with considerable clinical overlap between each other, such as fibroadipose overgrowth, hemihyperplasia multiple lipomatosis, congenital lipomatous overgrowth, vascular malformations, epidermal naevi, scoliosis/skeletal and spinal (CLOVES) syndrome, and megalencephaly-capillary malformation (MCM) syndrome, are caused by mutations in other signalling proteins of the RTK/PI3K/AKT/mTOR pathway

and constantly present with adipose dysregulation, either lipomatous lesions or regional lipohypoplasia (94). Mosaicism of lethal autosomal mutations only compatible with life in a mosaic state has been proven at the molecular level for Proteus, CLOVES and MCM syndromes, as well as for large/giant CMN (95).

In contrast, the molecular basis of BNS is unknown. Based on the spectrum of extracutaneous anomalies, one may assume that the causative gene(s) is involved in the regulation of adipose tissue distribution. Since BNS is expressed in a segmental pattern, a lethal autosomal mutation only surviving as a mosaic seems to be the most likely genetic explanation.

Although patients may feel significantly disturbed due to the conspicuousness of a Becker naevus, therapeutic modalities are limited. Sequelae of surgical excision may be more visible than the original lesion. Pigment removal by Er:YAG laser ablation was found superior to Q-switched Nd:YAG laser treatment (96). Ablative fractional laser therapy was estimated as moderately effective, but the results were impaired by post-inflammatory hyperpigmentation (97). One case was treated successfully with topical flutamide (98). Spironolactone as an anti-androgen agent was tried in one female with breast hypoplasia and was reported to lead to its enlargement one month after initiation of therapy (55). In some cases breast hypoplasia and bone abnormalities, such as scoliosis, were corrected surgically.

In conclusion, Becker naevus is a rather common, benign anomaly, whereas its association with structural anomalies of soft tissue, muscles and bones is a rare event. Since its original description, 73 observations of BNS, excluding questionable facial cases, were published in the medical literature retrievable by PubMed/MEDLINE. Including our report, the lower body was involved in 10 BNS cases. Patients with a diagnosis of Becker naevus should undergo clinical evaluation for associated soft tissue, muscular and skeletal abnormalities. If BNS is suspected, magnetic resonance imaging is the imaging technique of choice, which can support the diagnosis and which is advisable prior to any surgical intervention. Treatment options are limited.

503

ACKNOWLEDGEMENTS

The authors are grateful for the excellent clinical photographs taken by Gerhard A. Krämer, Department of Dermatology, Venereology and Allergology, University Hospital Würzburg, Germany.

The authors declare no conflicts of interest.

REFERENCES

- Tymen R, Forestier JF, Boutet B, Colomb D. Late Becker's nevus. One hundred cases (author's transl). Ann Dermatol Venereol 1981; 108: 41–46.
- Alfadley A, Hainau B, Al Robaee A, Banka N. Becker's melanosis: a report of 12 cases with atypical presentation. Int J Dermatol 2005; 44: 20–24.
- 3. De Almeida HL Jr, Duquia RP, Souza PR, Breunig Jde A. Prevalence and characteristics of Becker nevus in Brazilian 18-year-old males. Int J Dermatol 2010; 49: 718–720.
- Lambert JR, Willems P, Abs R, Van Roy B. Becker's nevus associated with chromosomal mosaicism and congenital adrenal hyperplasia. J Am Acad Dermatol 1994; 30: 655–657.
- Kim YJ, Han JH, Kang HY, Lee ES, Kim YC. Androgen receptor overexpression in Becker nevus: histopathologic and immunohistochemical analysis. J Cutan Pathol 2008; 35: 1121–1126.
- 6. Alfaro A, Torrelo A, Hernandez A, Zambrano A, Happle R. Becker nevus syndrome. Actas Dermosifilogr 2007; 98: 702–704.
- 7. Burgreen BC, Ackerman AB. Acneform lesions in Becker nevus. Cutis 1978; 21: 7617–7619.
- Agrawal S, Garg VK, Sah SP, Agarwalla A. Acne in Becker's nevus. Int J Dermatol 2001; 40: 583–585.
- Person JR, Longcope C. Becker's nevus: an androgen mediated hyperplasia with increased androgen receptors. J Am Acad Dermatol 1984; 10: 235–238.
- Downs AM, Mehta R, Lear JT, Peachey RD. Acne in a Becker's naevus: an androgen mediated link? Clin Exp Dermatol 1998; 23: 191–192.
- 11. Juhl M, Pappo E, Bain M. Acne isolated within a Becker nevus of a 14 year-old girl. Dermatol Online J 2015 Aug 15; 21 (8).
- 12. Lockshin BN, Spring S, Brogan B, Billings S. Eczematous dermatitis and prurigo nodularis confindes to a Becker's nevus. Int J Dermatol 2006; 45: 1465–1466.
- Terheyden P, Hornschuh B, Karl S, Becker JC, Bröcker EB. Lichen planus associated with Becker's nevus. J Am Acad Dermatol 1998; 38: 770–772.
- 14. Puri S, Nanda S, Grover C, Batra VV, Garg VK, Reddy BS. Congenital Becker nevus with lichen planus. Pediatr Dermatol 2005; 22: 328–330.
- Gupta S. Gupta S, Aggarwal K, Jain VK. Becker nevus with vitiligo and lichen planus: cocktail of dermatoses. N Am J Med Sci 2010; 2: 333–335.
- Wright RC. Another association with Becker's nevus. Arch Dermatol 1979; 115: 1035.
- 17. Singal A, Bhattacharya SN, Kumar S, Baruah MC. Hypopigmented pityriasis versicolor on Becker's naevus: hope for new method of treatment? Indian J Dermatol Venereol Leprol 1998; 64: 137–138.
- 18. Bhogal CS, Singal A, Baruah MC. Hypopigmented pityriasis versicolor developing on a pre-existing Becker's naevus. Indian J Dermatol Venereol Leprol 2002; 68: 43–44.
- Weinberg JM, Scheinfeld N, Tishler HR. Granuloma annulare restricted to Becker's naevus. Br J Dermatol 2004; 151: 245–246.
- 20. Do JE, Kim YJ, Kang HY. Hypohidrosis colocalized with Becker's naevus. Br J Dermatol 2007; 156: 766-767.
- 21. Criscione V, Telang GHT. Becker nevus with ichthyotic features. Arch Dermatol 2010; 146: 575–577.
- Honda M, Suzuki T, Kudoh K, Tagami H. Bowen's disease developing within a Becker's melanosis (Becker's naevus). Br J Dermatol 1997; 137: 659–661.
- Patrizi A, Medri M, Neri I, Fanti PA. Becker naevus associated with basal cell carcinoma, melanocytic naevus and smoothmuscle hamartoma. J Eur Acad Dermatol Venereol 2007;

- 21: 130-132.
- Buder K, Wendel AM, Cerroni L, Goebeler M, Kerstan A. A case of lymphomatoid papulosis limited to Becker's melanosis. Dermatology 2013; 226: 224–227.
- 25. Thappa DM, Garg BR, Prasad RR, Ratnakar C. Multiple leiomyoma cutis associated with Becker's nevus. J Dermatol 1996; 23: 719–720.
- 26. Park SBM, Song BH, Park EJ, Kwon ICH, Kim KH, Kim KJ. A case of Becker's nevus with osteoma cutis. Ann Dermatol 2011; 23: 247–249.
- Sciallis GF, Sciallis AP. Becker nevus with underlying desmoid tumor: a case report and review including Mayo Clinic's experience. Arch Dermatol 2010; 146: 1408–1412.
- 28. Happle R, Koopman RJ. Becker nevus syndrome. Am J Med Genet 1997; 68: 357–361.
- Fretzin DF, Whitney D. Familial Becker's nevus. J Am Acad Dermatol 1985; 12: 589–590.
- 30. Jain HC, Fisher BK. Familial Becker's nevus. Int J Dermatol 1989; 8: 263–264.
- Panizzon RG. Familial Becker's nevus. Int J Dermatol 1990;
 158.
- 32. Book SE, Glass AT, Laude TA. Congenital Becker's nevus with a familial association. Pediatr Dermatol 1997; 14: 373–375.
- 33. Maessen-Visch MB, Hulsmans RFHJ, Hulsmans FJH, Neumann HAM. Melanosis naeviformis of Becker and scoliosis: a coincidence? Acta Derm Venereol 1997; 77: 135–136.
- 34. Danarti R, König A, Salhi A, Bittar M, Happle R. Becker's nevus syndrome revisited. J Am Acad Dermatol 2004; 51: 965–969.
- 35. Wosyka H. Leiomyoblastoma cutis multiplex in segmentärer Anordnung. Dermatol Wochenschr 1934; 34: 1110–1112.
- 36. Copeman PW, Wilson-Jones E. Pigmented hairy epidermal nevus (Becker). Arch Dermatol 1965; 92: 249–251.
- Mascaro JM, Galy de Mascaro C, Pinol Aguade J. Historia natural del nevus de Becker. Med Cutan Ibero Latinoamer 1970; 4: 437–445.
- 38. Naranjo R, Delgado V, de Dulanto F, Herrera E, Armijo M. Melanosis de Becker. Actas Dermosifiliogr 1980; 71: 331–336.
- Smolle J. Becker'sche Melanose und oberflächliche zirkumskripte Sklerodermie. Akt Dermatol 1983; 9: 187–188.
- Glinick SE, Alper JC, Bogaars H, Brown JA. Becker's melanosis: associated abnormalities. J Am Acad Dermatol 1983; 9: 509-514.
- 41. Moore JA, Schosser RH. Becker's melanosis and hypoplasia of the breast and pectoralis major muscle. Pediatr Dermatol 1985; 3: 34–37.
- 42. Friedel J, Champy M, Seltan A, Grosshans E. Quel est votre diagnostic? Nevus de Becker avec hypoplasie mammaire ipsilaterale. Ann Dermatol Venereol 1988; 115: 1059–1060.
- Blanc F, Jeanmougin M, Civatte J. Naevus de Becker et hypoplasia mammaire. Ann Dermatol Venereol 1988; 115: 1127.
- Formigon M, Alsina MM, Mascaro JM, Rivera F. Becker's nevus and ipsilateral breast hypoplasia: androgen-receptor study in two patients. Arch Dermatol 1992; 128: 992–993.
- 45. Van Gerwen HJ, Koopman RJ, Steijlen PM, Happle R. Becker's melanosis with localized lipoatrophy and ipsilateral breast hypoplasia. Br J Dermatol 1993; 129: 123.
- Cambiaghi S, Brusasco A, Tadini G, Alessi E. Nevo di Becker congenito con ipoplasia mammaria ipsilaterale. G Ital Dermatol Venereol 1994; 129: 169–172.
- 47. Crone AM, James MP. Giant Becker's naevus with ipsilateral areolar hypoplasia and limb asymmetry. Clin Exp Dermatol 1997; 22: 240–241.
- Ibrahim K, Tallab T, Bahamdan K, Khare A. Becker's nevus and ipsilateral breast hypoplasia. J Saudi Soc Dermatol Venereol 1997; 5: 222–223.
- 49. Domján K, Török L. [Becker-naevus syndroma.] Bőrgyógy Venereol Sz 1999; 75: 3–5 (in Hungarian).
- 50. Sharma R, Mishra A. Becker's naevus with ipsilateral areolar hypoplasia in three males. Br J Dermatol 1997; 136: 471–472.
- Bittar M, Dierna A, Martinez de Lizarduy I. Sindrome nevus de Becker. Buenos Aires: Congress of the Sociedad Argentina de Dermatologia; 1998.
- 52. Salhi A, Ammar-Khodja A, Grossjans E, Ait-Belkacem F, Heid E, Happle R. Naevus de Becker et syndrome du naevus de Becker: 6 cas. Presented at 6th Maghrebian Congress of

- Dermatology; October 6-7, 1999; Algiers, Algeria.
- Angelo C, Grosso MG, Stella P, De Sio C, Passarelli F, Puddu P, Paradisi M. Becker's nevus syndrome. Cutis 2001; 68: 123–124.
- 54. Santos-Juanes J, Galache C, Curto JR, Carrasco MP, Ribas A, Sanchez del Rio J. Acneiform lesions in Becker's nevus and breast hypoplasia. Int J Dermatol 2002; 41: 699–700.
- 55. Jung JH, Kim YC, Park HJ, Cinn YW. Becker's nevus with ipsilateral breast hypoplasia: improvement with spironolactone. J Dermatol 2003; 30: 154–156.
- Da Le Torre C, Rodriguez Granados T, Roson E, Losada A. Sindrome del nevus de Becker con lesiones generalizadas. Actas Dermosifiliogr 2003; 94: 51.
- 57. Rasi A, Taghizadeh A, Yaghmaii B, Setareh-Shenas R. Becker's nevus with ipsilateral breast hypoplasia: a case report and review of literature. Arch Iran Med 2006; 9: 68–71.
- 58. Sirka CS, Puhan MR, Behera S, Mohanty P, Nanda M. Becker's nevus with ipsilateral breast hypoplasia. Indian J Dermatol Venereol Leprol 2009; 75: 202–203.
- Cosendey FE, Bernhard GA, Azulay DR, Martinez NS, Dias MFRG. Becker nevus syndrome. An Bras Dermatol 2010; 85: 380–384.
- Baeta, IGR, Perera ACF, Bittencourt FV, Viotti CV, Da Costa Junior SR. Becker's nevus syndrome – case report. An Bras Dermatol 2010; 85: 713–716.
- 61. Fernandes C, Agrawal A, Shreshtha BB, Yogi N, Cherian L. Becker's nevus syndrome with quadriparesis. BMJ Case Reports 2010; doi:10.1136/bcr.6.2010.3117.
- Patrizi A, Medri M, Raone B, Bianchi F, Aprile S, Neri I. Clinical characteristics of Becker's nevus in children. Report of 118 cases from Italy. Pediatr Dermatol 2012; 29: 571–574.
- Namkoong S, Kim JY, Gye J, Chung J, Hong SP, Park BC, Kim MH. Pigmented epithelioid melanocytoma developed in a patient with Becker nevus syndrome. J Dermatol 2012; 39: 811–812.
- 64. Schneider ME, Drahts R, Fritsche E, Hug U. The interesting case: unilateral hypoplasia of the breast in Becker nevus syndrome. Handchir Mikrochir Plast Chir 2014; 46: 266–267.
- 65. Pektas SD, Akoglu G, Metin A, Adiyaman NS, Demirseren ME. Becker nevus syndrome presented with ipsilateral breast hypoplasia. Indian J Dermatol 2014; 59: 634.
- 66. Urbani CE, Betti R. Supernumerary nipples and Becker's nevus: a previously undescribed association. Report of 9 patients including a subset with uropathies. Eur J Dermatol 1995; 5: 685–687.
- 67. Urbani CE, Betti R. Supernumerary nipples occurring together with Becker's naevus: an association involving one common paradominant trait? Hum Genet 1997; 100: 388–390.
- Urbani CE, Betti R. Polythelia within Becker's naevus. Dermatology 1998; 196: 251–252.
- Zarate-Moysen A, Feregrino-Hernandez HE, Delgado Fernandez A, Vega-Mernije E. Melanosis de Becker: informe de un caso. Bol Med Hosp Infant Mex 1992; 49: 762–765.
- 70. Verma S, Sharma YK, Deo K, Gupta A. Becker nevus syndrome; probably the first report of concurrent acrally located congenital BN, soft tissue hypertrophy and fused carpal bones. J Eur Acad Dermatol Venereol 2016; 30: 184–186.
- 71. Lucky AW, Saruk M, Lerner AB. Becker's nevus associated with limb asymmetry. Arch Dermatol 1981; 117: 234.
- 72. Chung HM, Chang YT, Chen CL, Wang WJ, Wong CK. Becker's melanosis associated with ipsilateral lower limb hyperplasia and pectus excavatum: a case report and review of the literature. Dermatol Sinica 2002; 20: 27–32.
- Cox NH. Becker's naevus of the thigh with lipoatrophy. Report of two cases. Clin Exp Dermatol 2002; 27: 27–28.
- Gauglitz G, Müller DS, Molin S, Ruzicka T, Herzinger T. Becker nevus of the leg with lipoatrophy. JAMA Dermatol 2013; 149: 1115–1116.
- Ramot Y, Maly A, Zlotogorski A. A rare case of multiple Becker's nevi in a checkerboard mosaic pattern. J Eur Acad Dermatol Venereol 2014; 28: 1573–1574.
- 76. Szylit JA, Grossman ME, Luyando Y, Olarte MR, Nagler H. Becker's nevus and an accessory scrotum: a unique occurrence. J Am Acad Dermatol 1986; 14: 905–907.
- 77. Hulsmans FJH, Hulsmans RFHJ, Dijkstra PF, van Ooy A.

- Abnormalities of soft tissue and bone associated with melanosis naeviformis of Becker: a clinicoradiological study in 40 patients. Br J Dermatol 1989; 121: 524–526.
- 78. Steiner D, Pessanha ACAF, Feola C, de Norais e Silva FA, Bialeski N, Buzzoni CAB. Do you know this syndrome? An Bras Dermatol 2011; 86: 165–166.
- 79. Glinick SE, Alper JA. Spectrum of Becker's melanosis changes is greater than believed. Arch Dermatol 1986; 122: 375.
- Friedlander-Barenboim S, Kamburoğlu K, Kaffe I. Clinical and radiological presentation of hemimaxillofacial dysplasia/ segmental odontomaxillary dysplasia: critical analysis and report of a case. Oral Surg Oral Med Oral Pathol Oral Radiol 2012; 113: 268–273.
- 81. Kim HJ, Kim KD, Lee MH. Becker's melanosis associated with fibrous dysplasia. Int J Dermatol 2002; 41: 284–286.
- Petraud A, Sury F, Perrinaud A, de Pinieux G, Laure B, Goga D. Becker's nevus and hemimaxillary hypoplasia: coincidence or syndrome? Rev Stomatol Chir Maxillofac Chir Orale 2013; 114: 34–37.
- 83. Jones AC, Ford MJ. Simultaneous occurrence of segmental odontomaxillary dysplasia and Becker's nevus. J Oral Maxillofac Surg 1999; 57: 1251–1254.
- Rai S, Malik R, Panjwani S, Misra D, Verma S. Unilateral segmental odontomaxillary dysplasia: a rare entity of 3 cases and review. Indian J Dent Res 2014; 25: 102–106.
- 85. Alshaiji JM, Handler MZ, Huo R, Freedman A, Schachner LA. HATS syndrome: hemimaxillary enlargement, asymmetry of the face, tooth abnormalities, and skin findings. Cutis 2014; 94: E18–21.
- Welsch MJ, Stein SL. A syndrome of hemimaxillary enlargement, asymmetry of the face, tooth abnormalities, and skin findings (HATS). Pediatr Dermatol 2004; 21: 448–451.
- 87. Dasegowda SB, Basavaraj G, Nischal K, Swaroop M, Umashankar N, Swamy SS. Becker's nevus syndrome. Indian J Dermatol 2014; 59: 421.
- Waelchli R, Williams J, Cole T, Dattani M, Hindmarsh P, Kennedy H, et al. Growth and hormone profiling in children with congenital melanocytic naevi. Br J Dermatol 2015; 173: 1471–1478.
- Patel KR, Chernock R, Lewis JS Jr, Raptis CA, Al Gilani M, Dehner LP. Lipomatous congenital melanocytic nevus presenting as a neck mass in a young adult. Head Neck Pathol 2013; 7: 404–408.
- 90. Kienast AK, Hoeger PH. Cutis marmorata telangiectatica congenita: a prospective study of 27 cases and review of the literature with proposal of diagnostic criteria. Clin Exp Dermatol 2009; 34: 319–323.
- 91. Castori M, Rinaldi R, Angelo C, Zambruno G, Grammatico P, Happle R. Phacomatosis cesioflammea with unilateral lipohypoplasia. Am J Med Genet A 2008; 146A: 492–495.
- 92. Thomas AC, Zeng Z, Rivière JB, O'Shaughnessy R, Al-Olabi L, St-Onge J, et al. Mosaic activating mutations in GNA11 and GNAQ are associated with phakomatosis pigmentovascularis and extensive dermal melanocytosis. J Invest Dermatol 2016; 136: 770–778.
- 93. Cohen MM Jr. Proteus syndrome review: molecular, clinical, and pathologic features. Clin Genet 2014; 85: 111–119.
- 94. Keppler-Noreuil KM, Sapp JC, Lindhurst MJ, Parker VE, Blumhorst C, Darling T, et al. Clinical delineation and natural history of the PIK3CA-related overgrowth spectrum. Am J Med Genet A 2014; 164A: 1713–1733.
- 95. Happle R. The categories of cutaneous mosaicism: A proposed classification. Am J Med Genet A 2016; 170A: 452–459.
- 96. Trelles MA, Allones I, Moreno-Arias GA, Vélez M. Becker's naevus: a comparative study between erbium:YAG and Q-switched neodymium:YAG; clinical and histopathological findings. Br J Dermatol 2005; 152: 308–313.
- 97. Meesters AA, Wind BS, Kroon MW, Wolkerstorfer A, van der Veen JP, Nieuweboer-Krobotová L, et al. Ablative fractional laser therapy as treatment for Becker nevus: a randomized controlled pilot study. J Am Acad Dermatol 2011; 65: 1173–1179.
- 98. Taheri A, Mansoori P, Sandoval LF, Feldman SR. Treatment of Becker nevus with topical flutamide. J Am Acad Dermatol 2013; 69: e147–148.